Procedure Date: 03/31/2014
Procedure: LEFT SHOULDER ARTHROSCOPY

Patient: JONES, DAVIS



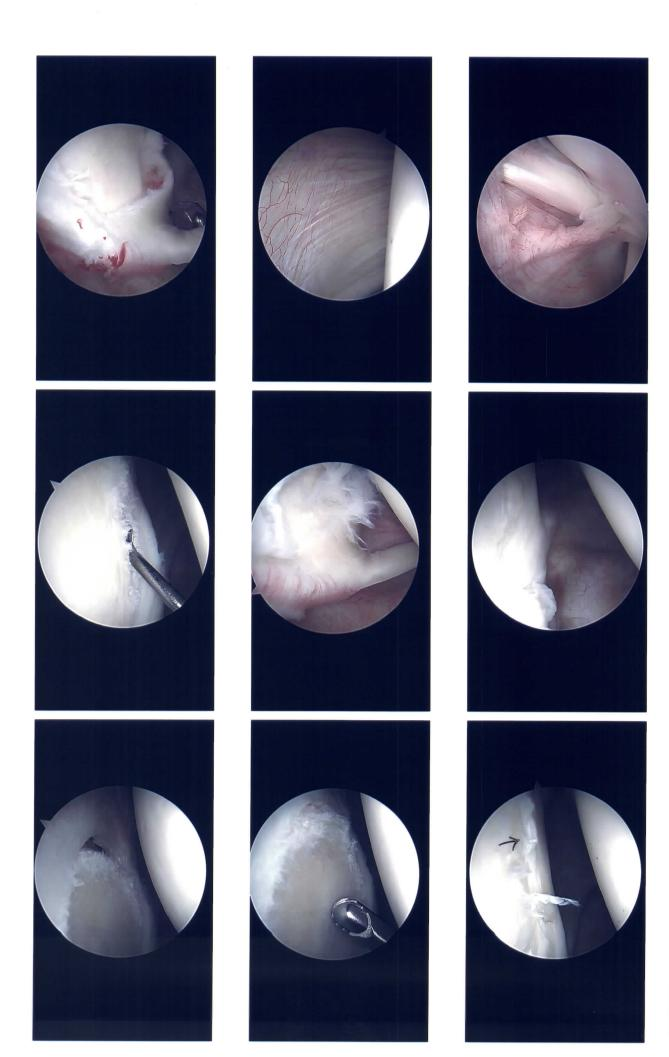

Procedure Date: 03/31/2014
Procedure: LEFT SHOULDER ARTHROSCOPY

Patient ID:

Patient: JONES, DAVIS